Journal of Cardiology and Clinical Practice

Volume 4 Issue 1



Case Report

Giant Multiloculated Left Ventricular Pseudoaneurysm

Negri Francesco^{1*}, Grilli Giulia², De Bellis Annamaria², Proclemer Alessandro¹ and Sinagra Gianfranco²

¹Azienda Sanitaria Universitaria Integrata di Udine (ASUID), University of Udine, Udine, Italy

*Corresponding author: Negri Francesco, Cardiology Unit, Azienda Sanitaria Universitaria Integrata di Udine (ASUID), Piazzale Santa Maria della Misericordia 15, 33100, Udine (UD), Italy; E-Mail: francesco_negri@yahoo.it

Received: March 01, 2021; Accepted: March 24, 2021; Published: March 25, 2021

A 85-year-old woman, with a previous history of pericarditis was admitted to the ED for dyspnoea with evident signs of congestive heart failure. The patient underwent two-dimensional transthoracic echocardiography that showed left ventricular ejection fraction of 40% with an akinetic postero-lateral wall. The postero-lateral wall shows a discontinuity of the myocardium at the apical segments with the evidence of a giant pseudoaneurysm (Ps): multiloculated in three different sac connected each other (Figure 1 panel A, online video 1).

The color-Doppler visualized at the neck of the Ps showed a systodiastolic turbulent jet filling the multiloculated structure (Figure 1 panel B; online video 2). The apical 3-chamber view confirmed the large neck of the multiloculated Ps (Figure 2 panel A). The previous patient history of pericarditis could have play a role, saving from dramatic rupture a silent myocardial infarction and leading to creation of a multiloculated sac. This case presents some complications of an untreated sub-acute myocardial infarction as Ps and mitral regurgitation secondary to the tethering of the mitral posterior leaflet. (Figure 2 panel B).

Considering the prohibitive surgical risk leading by age and comorbidities after discussion at Heart Teem the patient was stabilized on optimal medical therapy and discharged. Untreated left ventricular Ps leads to loss of anterograde stroke volume and systemic cardioembolic events [1,2]. After myocardial infarction other common causes of Ps are: cardiac surgery, bacterial endocarditis and chest trauma [3].

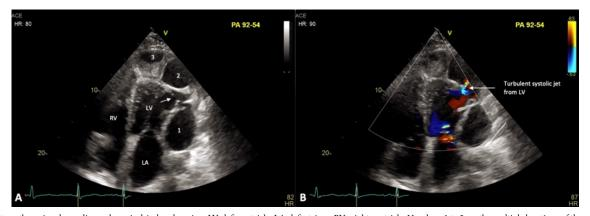

Figure 1: A. 2D transthoracic echocardiography, apical 4-chamber view. LV=left ventricle; LA=left atrium; RV=right ventricle; Numbers 1 to 3 are the multiple locations of the pseudoaneurysm. B. Color-Doppler echocardiography shows the communication with the Ps sac.

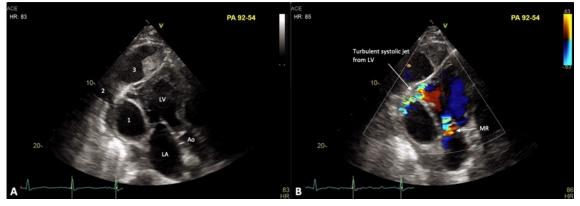

Figure 2: A. 2D transthoracic echocardiography, apical 3-chamber view. LV=left ventricle; LA=left atrium; Ao=aorta; Numbers to 3 are the multiple locations of the giant pseudoaneurysm. B. Color-Doppler echocardiography at apical 3-chamber view.

²Azienda Sanitaria Universitaria Integrata di Trieste (ASUITS), University of Trieste, Trieste, Italy

 $\textbf{\textit{Keywords:}} \ \ \textit{Acute myocardial infarction, Echocardiography, Left ventricular} \\ pseudoaneurysm$

References

- 1. Hung MJ, Wang CH, Cherng WJ (1998) Unruptured left ventricular pseudoaneurysm following myocardial infarction. *Heart* 80: 94-97. [crossref]
- Altinier A, Negri F, Belgrano M, Gianfranco Sinagra (2015) The eight-shaped heart: an incidental giant left ventricular pseudoaneurysm. Eur Heart J 36: 1488. [crossref]
- Frances C, Romero A, Grady D (1998) Left Ventricular Pseudoaneurysm. J Am Coll Cardiol 32: 557-561. [crossref]

Citation:

Francesco N, Giulia G, Annamaria DB, Alessandro P, Gianfranco S (2021) Giant Multiloculated Left Ventricular Pseudoaneurysm. J Cardiol Clin Pract Volume 4(1): 1-2.